

MORPHOLOGICAL, MORPHOMETRIC AND HISTOLOGICAL STUDIES ON THE INTERDIGITAL GLAND (SINUS INTERDIGITALIS) IN AKKARAMAN SHEEP BREED

Ramazan İlgün^{1*}, Zekeriya Özüdoğru¹, Ferhan Bölükbaş², Orhan Yavuz³

¹Department of Anatomy, Faculty of Veterinary Medicine, Aksaray University, Aksaray, Turkey
 ²Department of Histology and Embryology, Faculty of Veterinary Medicine, Aksaray University, Aksaray, Turkey
 ³Department of Pathology, Faculty of Veterinary Medicine, Aksaray University, Aksaray, Turkey

Abstract. The aim of our study is to examine the sinus interdigitalis structure of Akkaraman sheep, a different breed of sheep bred in Turkey. For this purpose, without any gender factor, was examined sinus interdigitalis structure on the fore and hind feets of 10 Akkaraman sheep, weigths between 52-68 kg where obtained from Aksaray Municipality Slaughterhouse after slaughtering small ruminants. In the study, sinus interdigitalis were dissected from the fore and hind feets. After morphometric measurements of sinus interdigitalis were taken, macroanatomical findings were examined and photographed. In all the feet, the gland extended between the phalanx proximalis and the phalanx media, was matt white, embedded in the fatty tissue, and the inner surface was covered with soft fine hairs. It was found that it resembles a thick fishing pin in shape with canal-shaped head with the tip pointing upwards, a neck that shows a sharp downward bend and bulging body part. According to the measurements, it was found that the measurements taken from the forefoot were higher than those of the hind foot. In the histological and histochemical tissue samples of the sinus interdigitalis, it was observed that the lumen of the gland was filled with secretions from the apocrine sweat glands and sebaceous glands. Important findings were revealed by different study methods of Sinus interdigitalis, which is an important anatomical structure in the fingers of Akkaraman sheep.

Keywords: Akkaraman sheep, Histological, Morphometrical, Sinus interdigitalis.

Corresponding Author: Ramazan İlgün, Associate Professor, Department of Anatomy, Faculty of Veterinary Medicine, Aksaray University, Aksaray, Turkey, Phone: 903822882863, e-mail: rilgun2017@gmail.com

Received: 20 January 2022;

Accepted: 18 March 2022;

Published: 28 April 2022.

1. Introduction

Akkaraman sheep which is a combined breed by efficiency that breeding in Turkey's central region is a domestic sheep breed that is generally white in color, large, long legs and drooping ears, with black spots on the head, nose, ears and feet, resistant to bad environmental conditions (Kaymakçı & Taşkın, 2008; <u>https://www.tarim.gov.tr/Haygem</u>). Skin glands have formed gl. tarsalis, gl. interdigitalis and gl. infraorbitalis specialized structures in various parts of the body in relation to reproduction in ruminants (Abbasi, 2009; Pourlis, 2010; König & Liebich, 2013; Kara *et al.*, 2020). It has been reported that as embryological development, sinus interdigitalis occurs as a result of invagination of the ectoderm layer towards the mesoderm layer (Sivachelvan, 1992). It has been reported that the secretions produced by the sinus interdigitalis, as the reproductive pheromone in sheep, interact in reproductive behavior between the breeds in mating and enable sheep

to follow each other (Uğurlu, 1991; Misk & Misk, 2013; Kara et al., 2020). Additionally. it has been reported that the secretion of the gland has fungicidal and bactericidal effects and has a protective feature against UV radiation (Abbasi et al., 2009). In literature (Janicki et al., 2003, Abbasi et al., 2009), while sinus interdigitalis is found in all 4 feet that in sheep-like species, in some species only the hind feet. The sinus interdigitalis is located in the front of the foot, in the space between the toes, on both sides of the midline of the foot, and is also called the sinus biflex and there are channels that open out sweat and sebaceous glands secretions (Calişlar, 1970; Kara et al., 2020). It is resembled to a pipe with a long and narrow neck and a blunt pouch (Aslan et al., 2010; Awaad et al., 2015; Kara et al., 2020). Histologically, the wall structure of this gland consists of epidermis, dermis and a capsule. The epidermis layer consists of squamous epithelium with a keratinized layer and the dermis layer contains muscle layer, hair follicles, sebaceous glands, sweat glands, and apocrine glands (Karahan et al., 2007; Kara et al., 2020). Although there are many studies in the literature about the morphological structure of sinus interdigitalis in various sheep and goat breeds (Parillo & Diverio, 2009; Avdic et al., 2013; Gürbüz et al., 2017; Kara et al., 2020) a comprehensive study has not been found on our native breed Akkaraman sheep which has been raised as the most important source of income in the Central Anatolia region from past to present. In this study, it was aimed to determine the macroanatomical structure, morphometry and histology of the sinus interdigitalis in Akkaraman sheep. It is thought that the findings obtained from this study will shed light on further studies.

2. Materials and Methods

In the study, the fore and hind feet of 10 Akkaraman sheep, weighing between 52-68 kg, obtained after slaughtering sheep from Aksaray Municipality Slaughterhouse, regardless of gender, were used as material. Fore and hind feet were cleaned by waiting 30 minutes in 1% Sodyum hidroklorür added water. Firstly, sinus interdigitalis were dissected from the fore and hind feet for macroanatomical and morphological examinations. After the morphometric measurements of the sinus interdigitalis were taken with a digital caliper (A Brand, Germany), the macroanatomical findings were examined and photographed. Nomina Anatomica Veterinaria (Icvgan, 2017) was taken as the basis for the terms used for naming.

Histological and histochemical studies

In tissue sampling, interdigital gland tissue samples taken from sheep for histological and histochemical examinations were fixed for 24 hours in 10% buffered formol-saline solution (pH 7.4), then dehydrated, cleaned and embedded in paraffin blocks. Sections of 6 µm thickness taken from the blocks were stained with Crossmon's triple staining methods (Hematoxylin eosin (H&E), Periodic Acid Schiff (PAS), Alcian Blue staining methods (Crossman, 1937; Culling *et al.*, 1985; Misk & Misk, 2013). All samples were examined under a light microscope (Leica DM2500, Leica Microsystems GmbH, Wetzlar, Germany) and photographs were taken with a 3.3 megapixel digital camera (Leica DFC 320).

Statistical analysis

SPSS version 22 was used for statistical analysis. T-Test pairs were applied in the analysis of the data obtained from the fore and hind, right and left feet. Mean and (\pm)

standard deviation values of all data were calculated. Statistical differences were admitted significant at p < 0.05.

3. Results

Fore and hind feet of Akkaraman sheep were dissected. There were sinus interdigitalis glands in both fore and hind feet. In all the feet, the gland extended between the phalanx proximalis and the phalanx media was matte white, embedded in the fat tissue, and the inner surface was covered with soft fine hairs. It was found that it resembles a thick fishing pin in shape with canal-shaped head with the tip pointing upwards, a neck that shows a sharp downward bend and bulging body part. The body part was in the middle of the phalanx media, and the hole of the canal was covered with fine hairs at the level of Articulatio phalangis proximalis (Figure 1, 2, 3). In all measurements on the head, neck and body parts of the sinus interdigitalis, it was found that the measurement values of the forefeet were higher than those of the hind feet.

	Forefeet (Mean ± SEM)	Hind feet (Mean ± SEM)	(p) value
Sinus interdigitalis weight	$0.758 \pm 0.064*$	0.534 ± 0.050	0.013
Excretory duct lenght	25.495 ± 1.023	22.861 ± 1.057	0.090
Excretory duct width	3.439 ± 0.187	3.118 ± 0.178	0.230
Corpus lenght	$15.518 \pm 0.739*$	12.316 ± 0.947	0.016
Corpus width	6.596 ± 0.421	6.209 ± 0.439	0.533
Flexura lenght	7.203 ± 0.325	6.276 ±0.448	0.112

Table 1. The statistics of measuring results of the sinus interdigitalis

Significant (P<0.05); not significant (P>0.05).

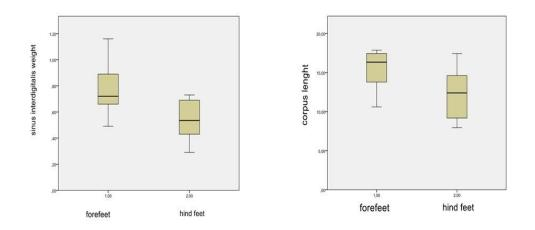

Figure 1. Statistically significant graphical views of the blot

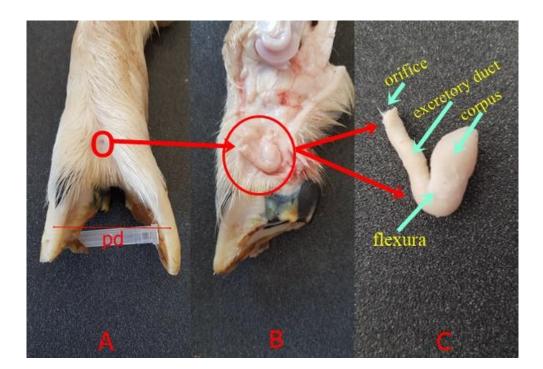

Figure 2. (A) Dorsal view of Akkaraman sheep' forefeet, (pd) digit, (B) Medial view of the interdigital region in Akkaraman sheep, (C) Appearance of the sinus interdigitalis



Figure 3. (D) Sinus interdigitalis and its parts (lateral of views). (a) flexura length,
(b) excretory duct length, (c) corpus length, (d) corpus width, (e) excretory duct width.
(E) Internal view of sinus interdigitalis

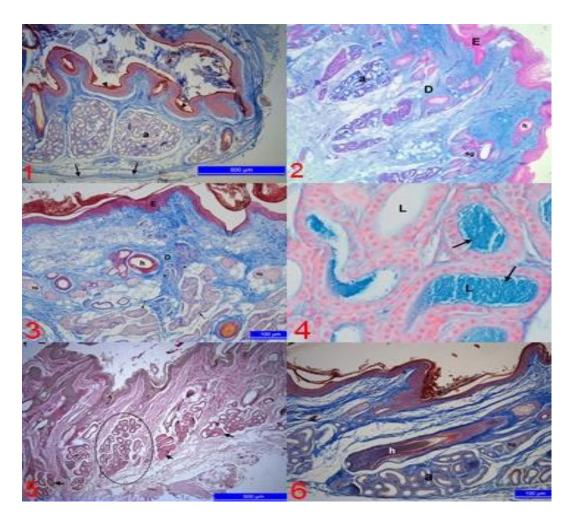

Figure 4. (1) Histologic structure of the sinus interdigitalis of sheep. Epidermis keratinized layer (arrowhead), apocrine sweat glands (a), interdigital lumen filled with mass secretion (ms), Collagen fibres (arrows) in the capsule. Crossman's triple staining. Bar: 500 μ m. (2). Epidermis (E), dermis (D), hair foolicles (h), sebaceous glands (Sg), apocrine sweat glands of the interdigital sinus of the sheep (a), Alcian blue staining (Ph 2.5). Bar: 500 μ m. (3). Epidermis (E), dermis (D), hair foolicles (h), sebaceous glands (Sg), apocrine sweat glands (arrows), arrector pili muscle (arrowheads), Crossman's triple staining. Bar: 200 μ m. (4). AB (+) secretion of apocrine glands in the sinus interdigitalis (arrows), the lumen of apocrine sweat gland (L), Alcian blue staining (Ph 2.5). Bar: 50 μ m. (5). PAS (+) secretion of apocrine glands in the sinus interdigitalis (arrows), apocrine sweat glands (circle shape), PAS staining. Bar: 500 μ m. (6). Hair foolicles (h), sebaceous glands (Sg), apocrine sweat glands (a), Crossmon's triple staining. Bar: 200 μ m.

In the statistical test measurements, it was observed that the weight and body length measurements of the forefoot sinus interdigitalis were statistically significant at P <0.05 levels. It has been determined that the excretory duct length, excretory duct width, body width and flexura measurements between the fore and hind feet are insignificant (Table 1; p < 0.05).

On histological examinations, the lumen of the interdigital gland was filled with secretions from the apocrine sweat glands and sebaceous glands (Figure 3, 4). It was observed that the wall of the sinus interdigitalis consisted of three layers: epidermis, dermis and fibrous capsule. The epidermis layer consisted from squamous keratinized

epithelium. Hair follicles, sebaceous glands, muscle fibers, nerve plexus, arrector pili muscles and many large apocrine sweat glands were detected in the dermis. Each hair follicle of different sizes was surrounded by connective tissue, and arrector pili muscles and sebaceous glands were seen around the hair follicles (Figure 3, 4). The fibrous capsule surrounding the outside of the sinus interdigitalis was a tight connective tissue structure consisting of parallel collagen fiber bundles containing blood vessels, nerves and fat cells (Figure 4).

Apocrine sweat glands were located like in clusters in the lower part of the dermis (Figure 4). The epithelium of the apocrine gland separated by connective tissue regions consisted of single-layered cubic cells (Figure 4). Apocrine sweat gland secretion, PAS and AB reacted positively (Figure 4). This reaction shows respectively that the apocrine gland secretion consists of neutral mucopolysaccharides and sulfated acidic mucopolysaccharides.

4. Discussion and Conclusion

Janicki *et al.* (2003) reported that sinus interdigitalis was found only on the hind feet of the male roe and not on the forefeet. In other literature reviews, it has been reported that in sheep, the sinus interdigitalis is present in both the fore and hind feet, and it has an excretory duct flowing hole in its structure and resembles a pipe consisting of neck and body in shape (Awaad *et al.*, 2015; Behzad Mobini & Adermanabadi, 2017; Gürbüz *et al.*, 2017).

Çalışlar (1970) reported that there was no sinus interdigitalis in the feet of Ankara and hair goats, and some authors Karahan *et al.* (2007) and Bahadır & Yakısık (1988) reported that this gland was rudimentary in goats. In this study, it was determined that Akkaraman sheep were found on both fore and hind feet and resembled a thick fishing pin with its bulging body part. Some researchers have reported that in various sheep species such as Dubska Paramenka, Egyptian Native, Hemshin, Hasmer and Hasak sheep, the body part of the gland is in the middle of the phalanx media and the excretory duct hole is at the level of articulatio phalangis proximalis. (Uğurlu 1991; Avdic *et al.*, 2013; Awaad *et al.*, 2015; Gürbüz *et al.*, 2017; Kara *et al.*, 2020).

The body part of the sinus interdigitalis and the place where the hole was located was also similar to the literature information in Akkaraman sheep.

The gland weight of sinus interdigitalis was reported respectively 1.05 g and 0.56 g in Hasak (Kara *et al.*, 2020), sheep for the fore and hind feet and 1 g and 0.6 g in Hasmer (*Kara et al.*, 2020) sheep and 1.88 g and 0.95 g in Hemshin (Gürbüz *et al.*, 2017) sheep and 1.25 g and 0.81 g in awassi sheep (Y1lmaz *et al.*, 2017). In Akkaraman sheep, which are our research material, it was determined as 0.76 g in fore and 0.53 g in hind feet. According this informations, it was observed that Akkaraman sheep had lower fore and hind foots sinus interdigitalis weights than Hasak, Hasmer, Hemshin and Awassi sheep. It has been determined that the canal length (25,49 mm \pm 1,02) and diameter (3,43 mm \pm 0,1) of the sinus interdigitalis in the fore feet of Akkaraman sheep are longer and larger than the excretory duct length (22,86 mm \pm 1,05) and diameter (3,36 \pm 0,17) of the hind feet. According to the previous studies, fore and hind feet lengths and diameters were similarin some sheep breeds such as Hemshin, Iran Bakhtiari, Hasmer and Hasak sheep (Gürbüz *et al.*, 2017, Behzad Mobini & Adermanabadi, 2017, Kara *et al.*, 2020). However, it was determined that they did not similar on the fore and hind feet lengths of Kivircik sheep (Demiraslan *et al.*, 2014).

Body length and diameter of sinus interdigitalis in the fore and hind feet were reported (Kara et al., 2020) to be 16.33 and 6.73; 12.89 and 5.24 in Hasak sheep (Kara et al., 2020); 17.25 and 7.15; 13.67 and 5.59 in Hasmer sheep (Kara et al., 2020), respectively. In our study, the body length and diameter of the sinus interdigitalis in the fore and hind feet of Akkaraman sheep were determined as 15,51±0,73; 6,59±0,42 and 12,21±0,94; 6,20±0,43, respectively. In appropriately with the literature data of our findings, it is concluded that the body length and diameter of the forefoot are larger than the hindfoot. Nevertheless, according to the literature information, Demiraslan et al. (2014) reports that the diameter of body of the sinus interdigitalis of the hind leg is bigger than that of the fore foot in Kivircik sheep, Uğurlu (1991) reports that there is no significant morphological difference between sinus interdigitalis in the fore and hind feet. In the literature, it has been reported that the wall structure of histological examinations of sinus interdigitalis: the gland consists of three layers: epidermis, dermis and fibrous capsule in Tuj (Aslan et al., 2010), Akkaraman (Karahan et al., 2007), Kivircik (Süzer et al., 2016), the native sheep of Egyptian (Baladi sheep and goats) (Parillo & Diverio, 2009) and Iran native sheep (Abbasi et al., 2009), Barbados black belly (Mohamed & Adogwa, 2016). Janicki et al. (2003), unlike the roe deer, reports that there is no connective tissue in the interdigital gland. In our study, the histological and histochemical findings of the layers of the gland were similar to those of Tuj (Aslan et al., 2010), Akkaraman (Karahan et al., 2007), Kivircik (Uğurlu, 1991), Barbados black belly (Mohamed & Adogwa, 2016) and native sheep of Egyptian (Baladi sheep and goats), and Iranian native sheep (Lori sheep) (Abbasi et al., 2009).

In histological examinations, Süzer *et al.* (2016) is reported that sinus interdigitalis has hair follicles, sebaceous and sweat glands, and m. arrector pili in the dermis layer in Kivircik sheeps; Mohamed & Adogwa, (2016) is reported in Barbados black belly sheep. Aslan *et al.* (2010) reported that in Tuj sheep, there are lymph nodes in addition to these formations in the dermis layer. In our research material, similar structures were detected in the dermis in coherently with the literatüre (Süzer *et al.* 2016; Mohamed & Adogwa, 2016). But lymph nodes were not found. Histochemically, apocrine sweat gland secretion showed positive reaction in Hasmer (Kara *et al.*, 2020) and Hasak (Kara *et al.*, 2020) sheep, Awaad *et al.* (2015) Egypt native sheep (Baladi sheep and goats), Parillo & Diverio (2009) Red deer, whereas apocrine sweat gland secretion showed positive reaction in Iranian native sheep (Lori sheep). In our study, both PAS and AB were found to be positive.

The macroanatomical, morphometric, histological and histochemical features of the sinus interdigitalis of Akkaraman sheep showed significant similarities with other sheep breeds. However, it is thought that the difference in some findings may be due to the place of life, different diet and genetic characteristics. It is expected to be a resource for studies about Akkaraman sheep.

References

- Abbasi, M., Gharzi, A., Mohammadzadeh, S. & Karimi, H. (2009). Morphology and histology of the interdigital gland in an Iranian native breed of sheep. *Journal of Animal and Veterinary Advances*, 8, 1157-1161.
- Aslan, K., Kürtül, İ., Nazlı, M. & Ateş, S. (2010). Morphologic features of the interdigital sinus of the Tuj sheep. *Journal of the Faculty of Veterinary Medicine, Kafkas University*, 16, 623-626.

- Avdic, R., Katica, A., Malco, N., Softic, A., Tandir, F., Cengic, B., Bejdic, P., Cutahija, V.& Hadziomerovic, N. (2013). Morphological characteristics of interdigital diverticulum (sinus cutaneous interdigitalis) of Dubska Pramenka. *Biotehnologija u stocarstvu, 29*(3), 441–448.
- Awaad, A.S., Tawfiek, M.G., Moawad, U.K., Abdel Razak, A.H.& Abedallah, B.A. (2015). Morphohistological and surgical anatomy of the sinus interdigitalis in Egyptian native breeds of sheep. *Beni-Seuf Univ Journal Appl Science*, 4, 157-166.
- Bahadır, A., Yakışık, M. (1988). Morphology of interdigital sinus in native hair goat. *Journal of Uludag University Faculty Veterinary Medicine*, 7, 87-92 (in Turkish).
- Behzad Mobini, B., Adermanabadi, V.R. (2017). Effect of sex on histological and histochemical structures of interdigital sinus in adult Bakhtiari sheep of Iran. *Iranian Journal of Veterinary Science and Technology*, 9(1), 33-38.
- Culling, F.A., Allison, R.T., Barr, W.T. (1985). *Cellular Pathology Technique*. London, Butterworts and Comp. Ltd, 20-30.
- Crossman, G.(1937). A modification of Mallory's connective tissue stain with a discussion of the principles involved. *Anatomical Record*, 33-34.
- Çalışlar, T. (1970). Morphological features of sinus interdigitalis. *Veterinary Journal of Ankara University*, 37-41 (in Turkish).
- Demiraslan, Y., Akbulut, Y., Deprem, T., Karadağ, Sari E. & Aslan, K. (2014). Morphological and morphometrical characteristics of the interdigital gland in Kivircik sheep. *Turkish Journal of Veterinary and Animal Science*, 38, 1-5.
- Gürbüz, I., Demiraslan, Y., Karadağ, Sari E. & Aslan, K. (2017). Morphologic and morphometric structure and arterial vascularization of glandula interdigitalis in male hemshin sheep. *Journal of the Faculty of Veterinary Medicine, Kafkas University*, 23, 241–246.
- International Committe On Veterinary Gross Anatomical Nomenclature (Icvgan) (2017). General assembly of the World Association on Veterinary Anatomists. Nomina Anatomica Veterinaria, 6th edition, Gent, 100-200.
- Janicki, Z., Hraste, A., Slavica, A., Konjeviæ, D., Marinoviæ, Z., Stubièan D. (2003). Morphohistological characteristics of the interdigital gland in the roe buck (*Capreolus capreolus L*). Veterinarski arhiv, 73, 27–37.
- Kara, H., Gedikli, S., Özüdogru, Z., Özdemir, D., Balkaya, H. (2020). A morphological, morphometrical and histological investigation of the interdigital gland in Hasmer and Hasak sheep. *Folia Morphologica*, 79, 742-747.
- Karahan, S., Yildiz, D., Bolat, D. (2007). Scanning electron microscopic features of the ovine interdigital sinus. *Acta Veterinaria Hungarica*, 55(4), 417–424.
- Kaymakçı, M., Taşkın, T. (2008). Sheep Crossbreeding Studies in Turkey. *Journal of Animal* production, 49(2), 43-51.
- König, H.E., Liebich, H.G. (2013). Veterinary anatomy of domestic mammals: textbook and colour atlas. Schattauer Verlag.
- Misk, T.N., Misk, N.A. (2013). Surgical excision of interdigital pouch and cyst in sheep. International Journal Veterinary Medicine: Research and Reports, 1-8.
- Mohamed, R., Adogwa, A. (2016). Gross and microscopic features of the interdigital sinus in the Barbados black belly sheep in Trinidad. *International Journal of Current Research in Medical Sciences*, 2(7), 22-27.
- Parillo, F., Diverio, S. (2009). Glycocomposition of the apocrine interdigital gland secretions in the fallow deer (*Damadama*). *Research in Veterinary Science*, 86, 194-199.
- Pourlis A. (2010). Functional morphological characteristics of the interdigital sinus in the sheep. *Folia Morphologica*, 69,107-111.
- Sivachelvan, M.N., Yahaya, A. & Chibuzo, G.A. (1992). Developmental changes in the interdigital pouch of Yankasa sheep. *Small Ruminat Research*, 9, 303–312.
- Süzer, B., Özgüden Akkoç, C.G., Arıcan, İ. & Yıldız, H. (2016). Morphological and immunohistochemical features of interdigital sinus in Kivircik sheep. *Journal of the Faculty of Veterinary Medicine, Kafkas University*, 22, 69-73.

Uğurlu, S. (1991). The studies on light microscopic structure of the sinus interdigitalis of sheep. Journal Faculty Veterinary Medicine İstanbul University, 17(1), 1-7 (in Turkish).

Yılmaz, B., Yılmaz, R., Demircioğlu, I., Arıcan, I. (2017). Morphological and histological structure of the interdigital gland in Awassi sheep (*Ovis aries*). *Turkish Journal of Veterinary and Animal Sciences*, 41, 380–386.

https://www.tarim.gov.tr/Haygem.